Day 0

- 82 y male
- Healthy and fit
- Fell in the bunker on the golf course
- Previous herniated disc with right foot drop and reduced sensitivity on the dorsum of the foot – no new neurological symptoms
- Clear pulse in ADP
- Former smoker – 10 cigarettes/day for 20 years
- Closed fracture
- No blisters



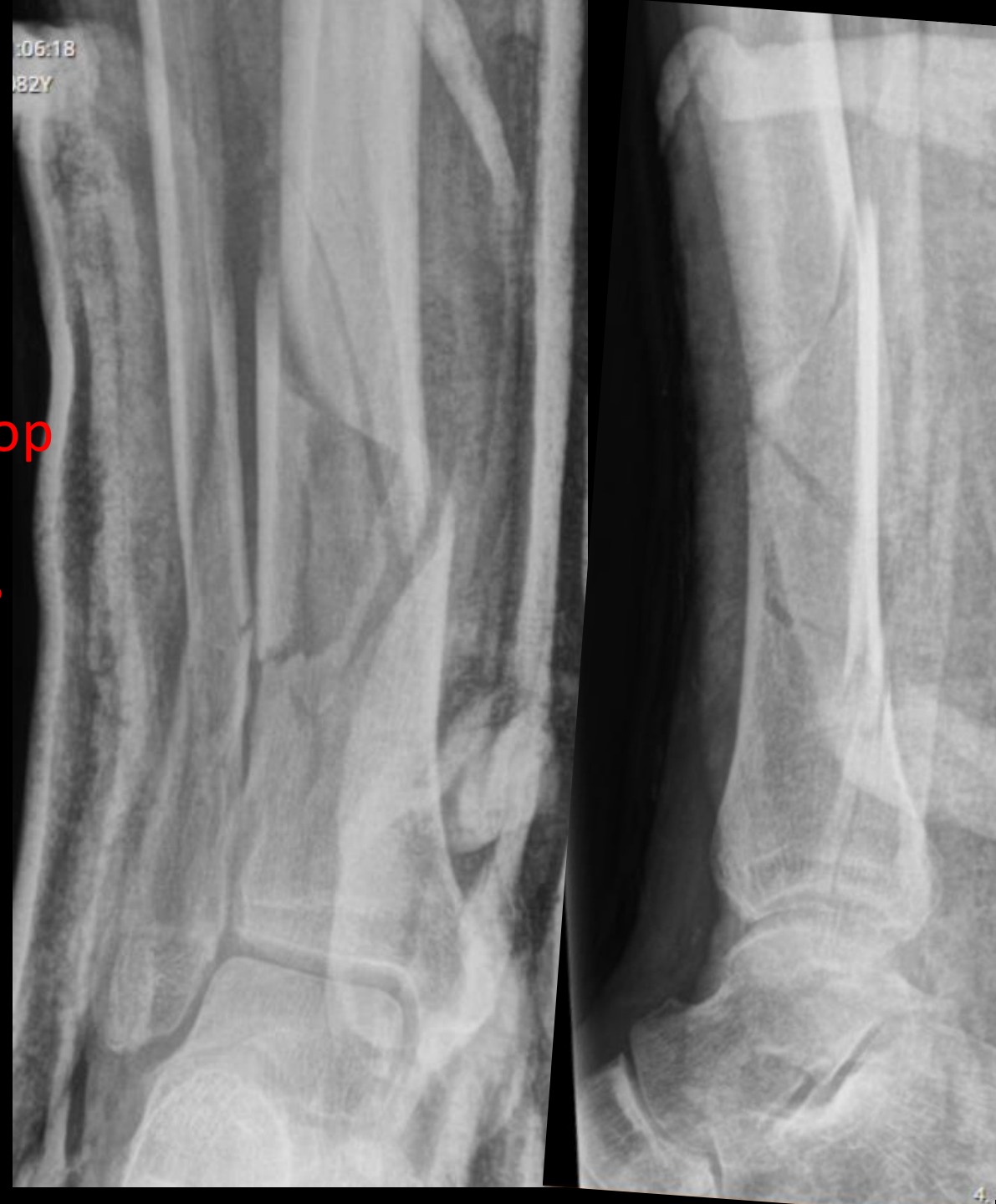

Day 0



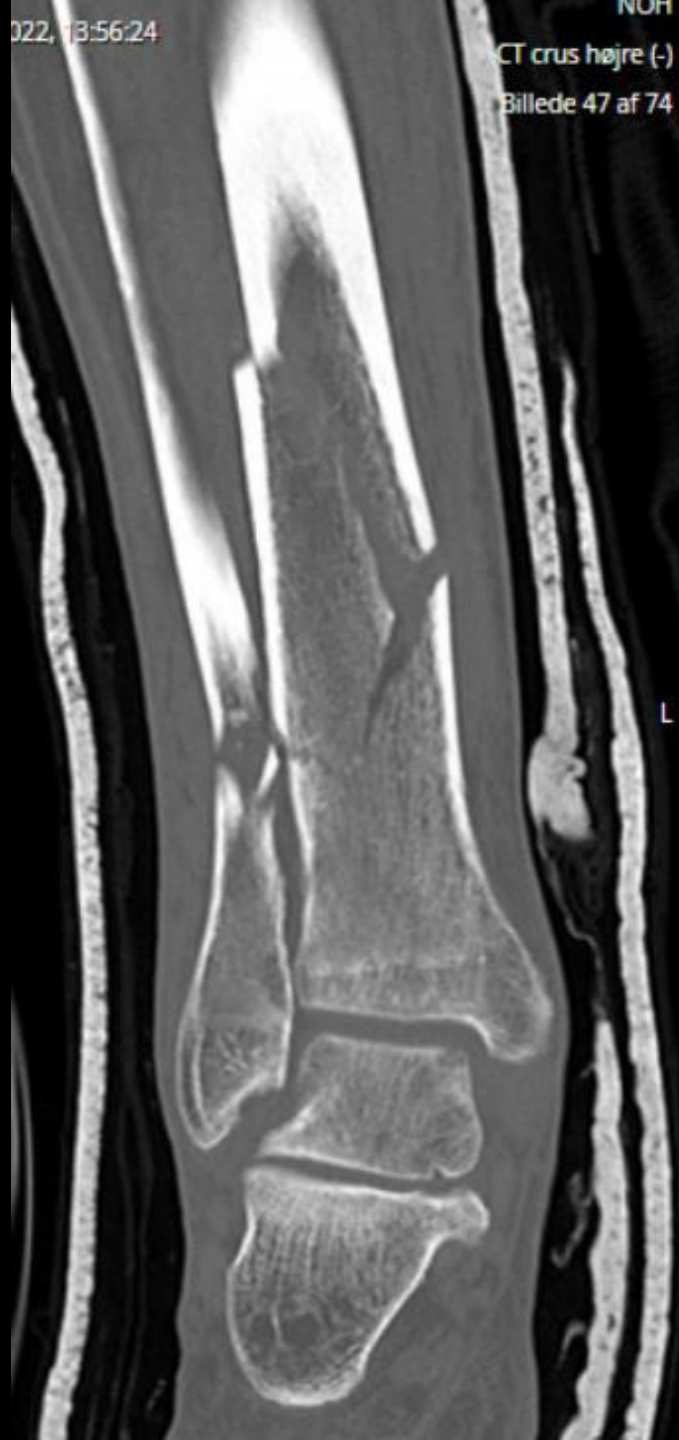

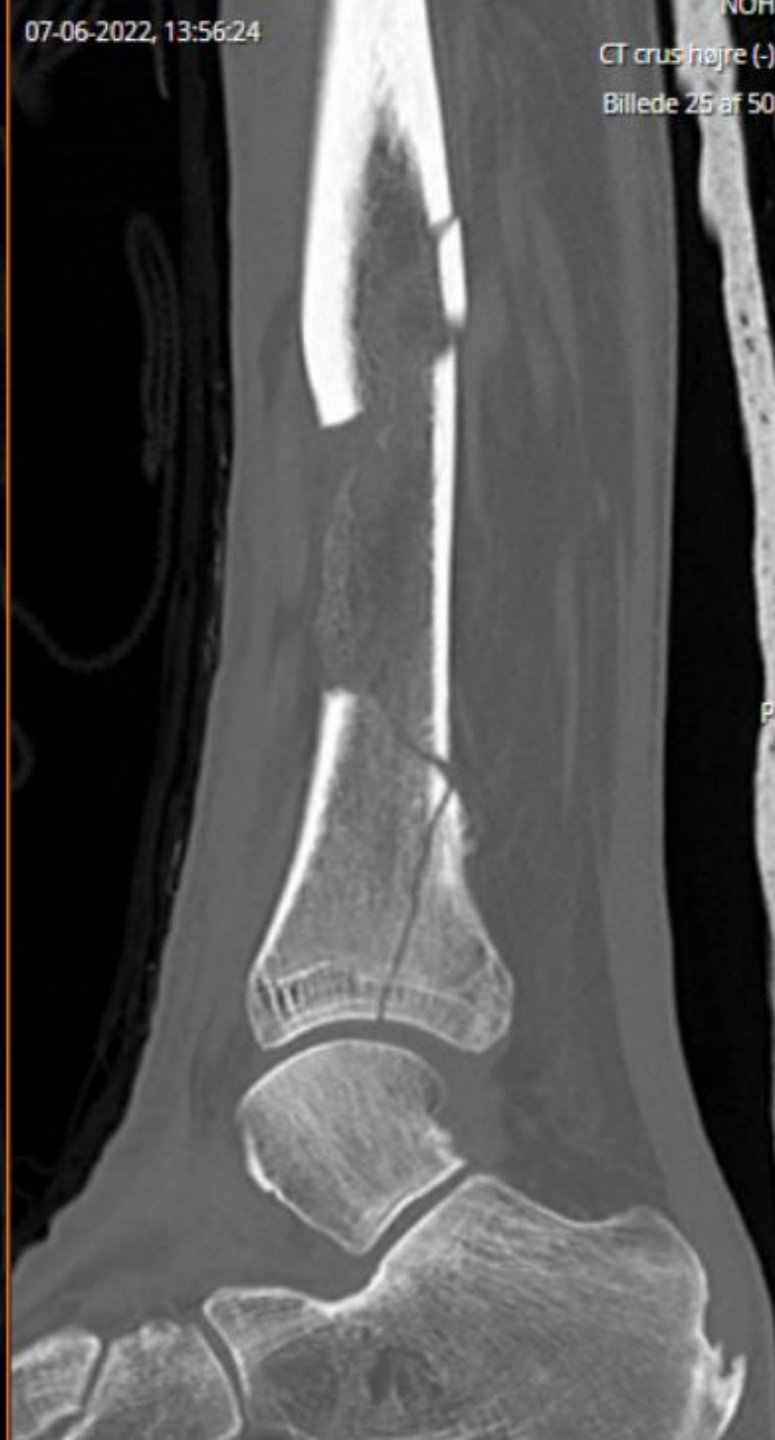

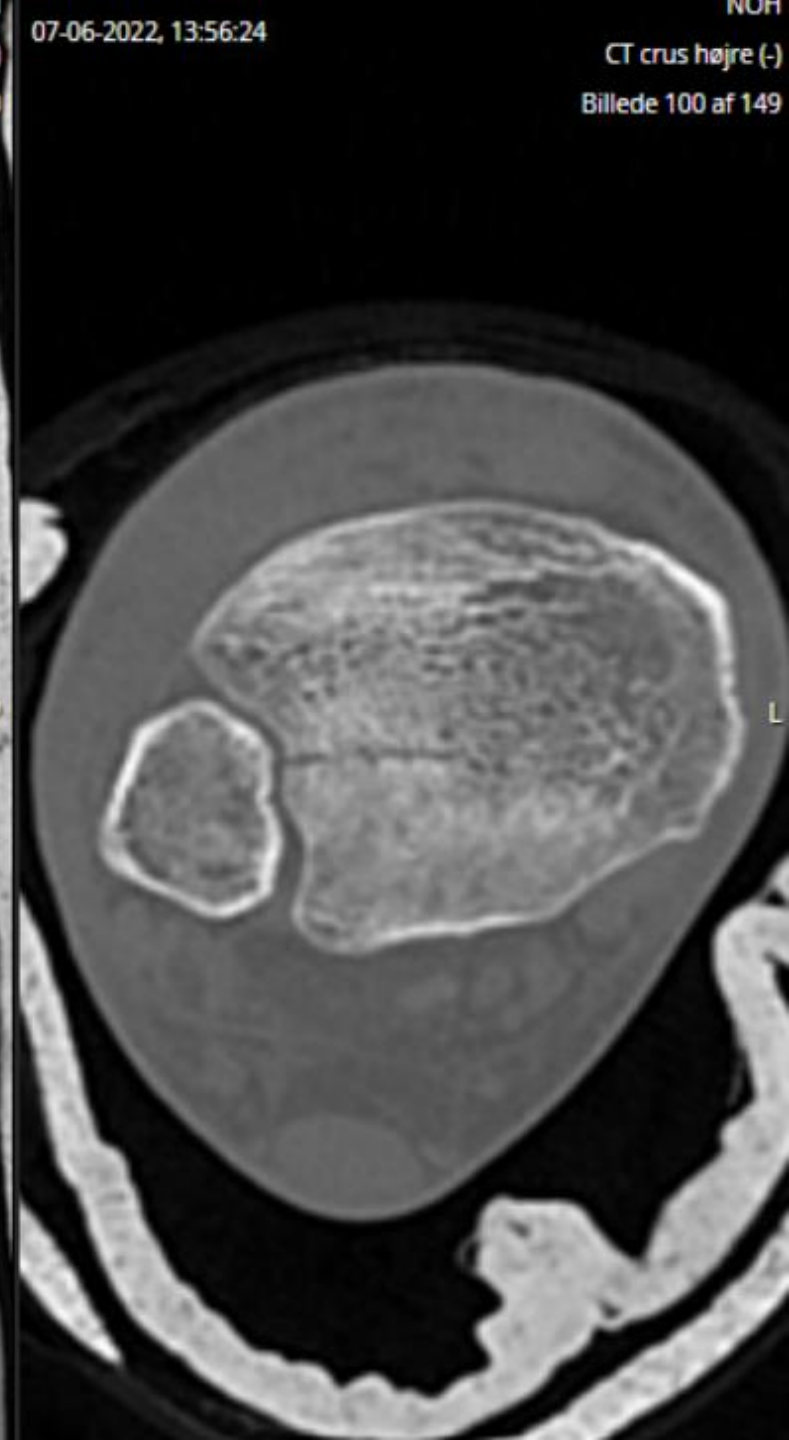

Day 0

07-06-2022, 13:56:24

NOH

CT crus højre (-)

Billede 1 af 36

L

F

8. Tynd blød VR VR

07-06-2022, 13:56:24

NOH

CT crus højre (-)

Billede 26 af 36

AR

F

8. Tynd blød VR VR

07-06-2022, 13:56:24

CT crus hø

Billede 19

F

8. Tynd blød VR VR



CT crus
Billede

F

8. Tynd blød VR VR

Day 3



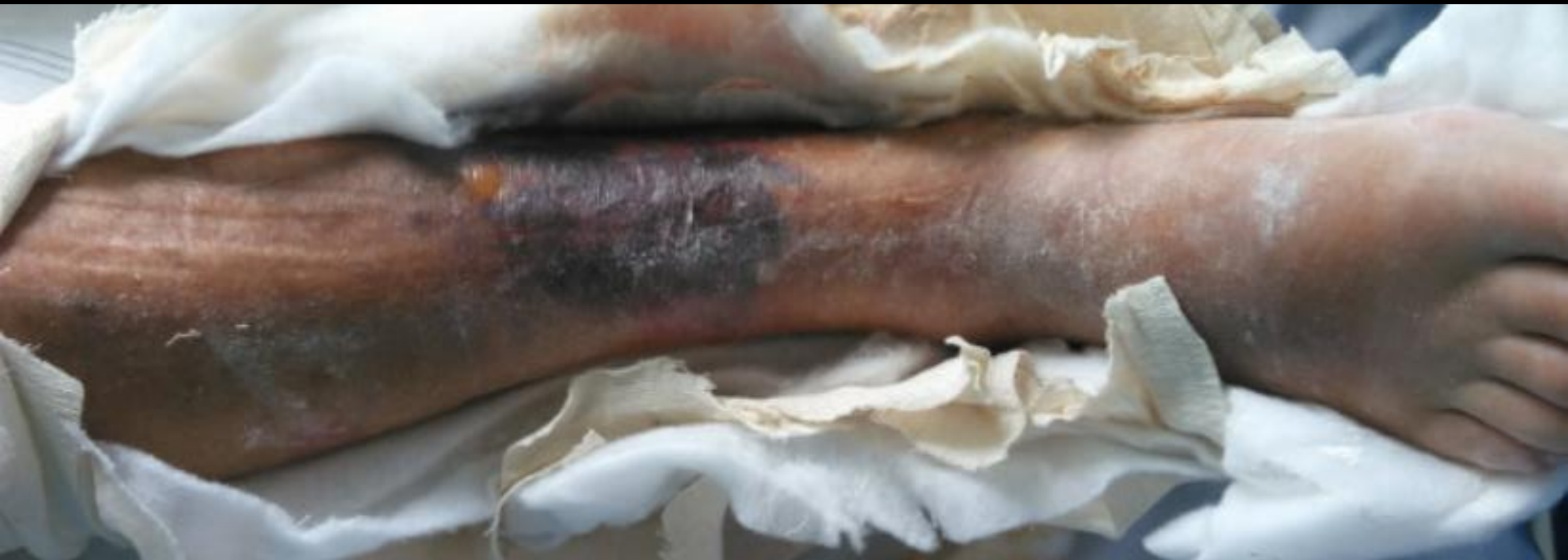

Day 4



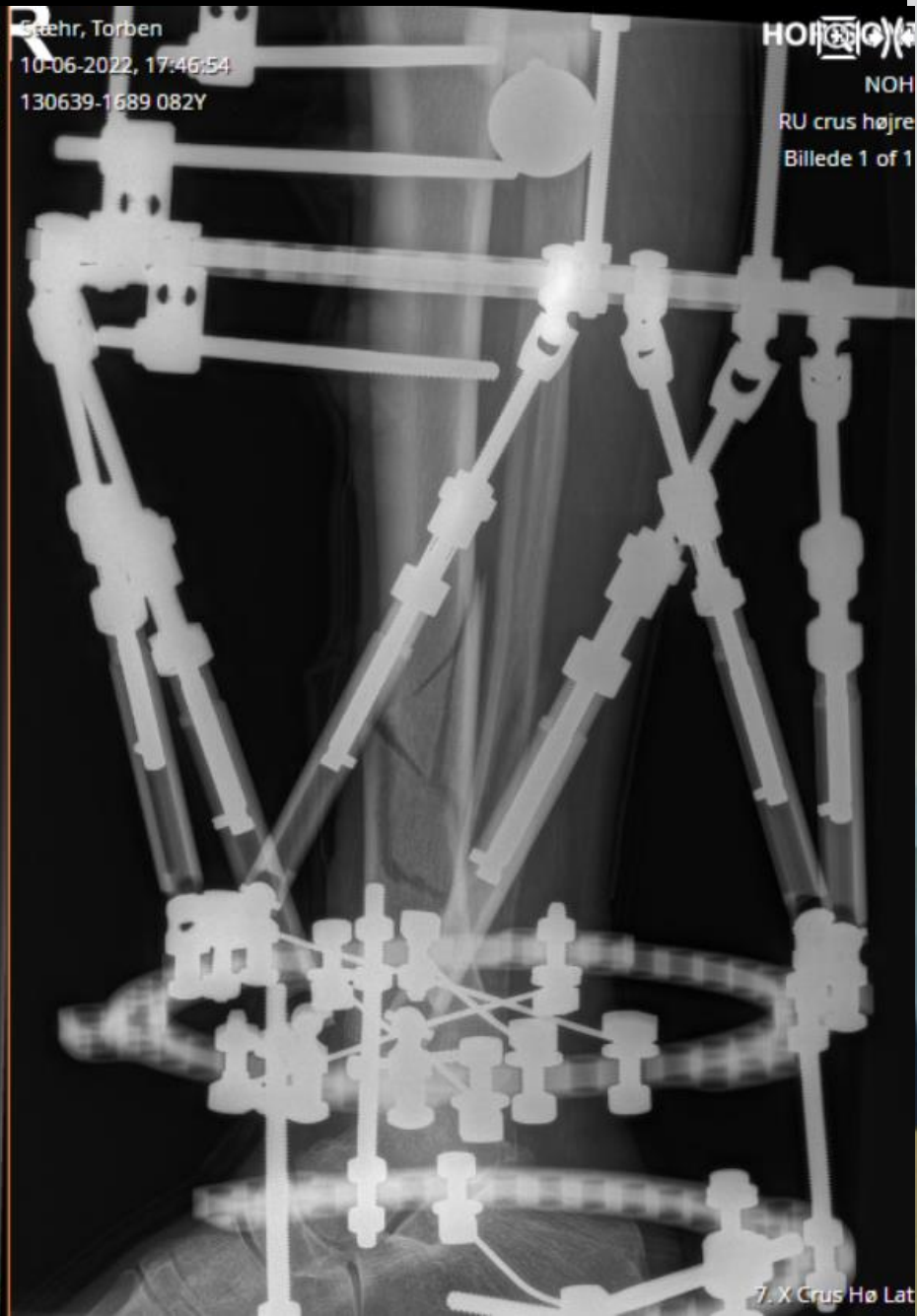

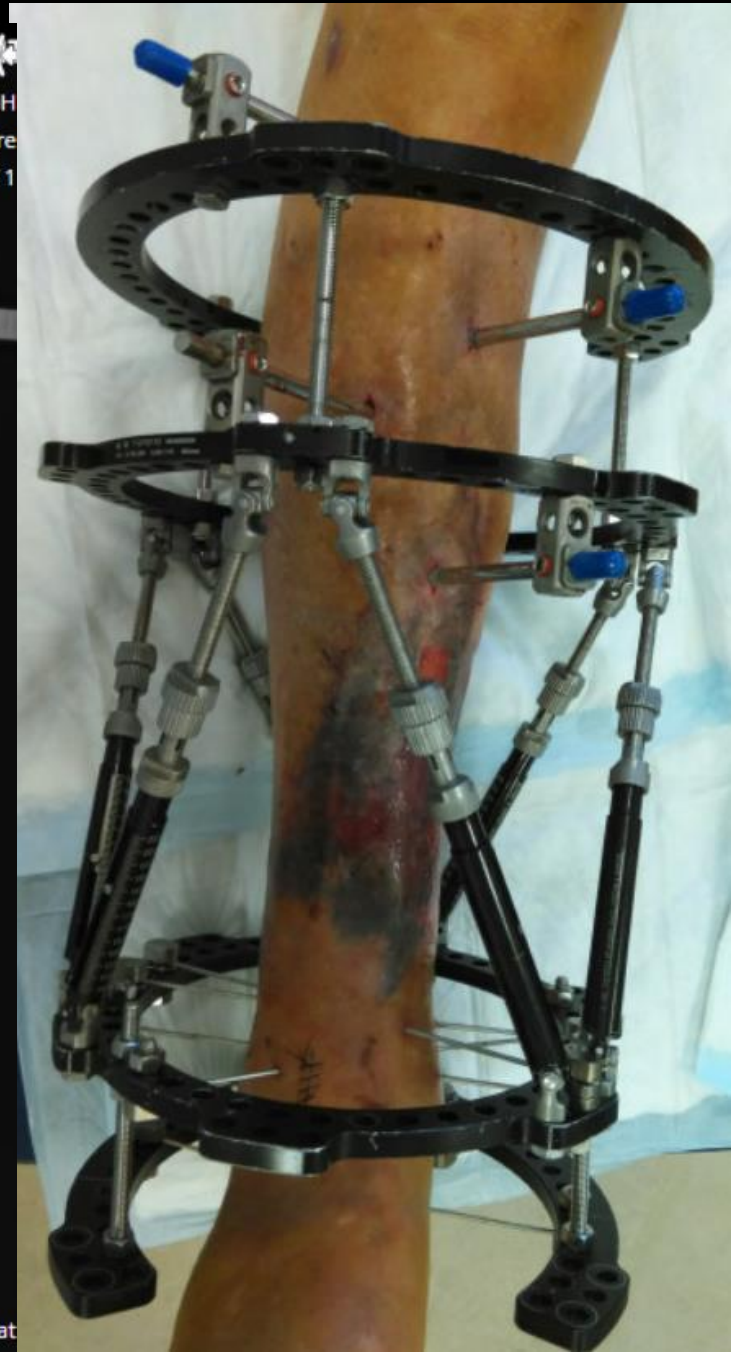

Day 4

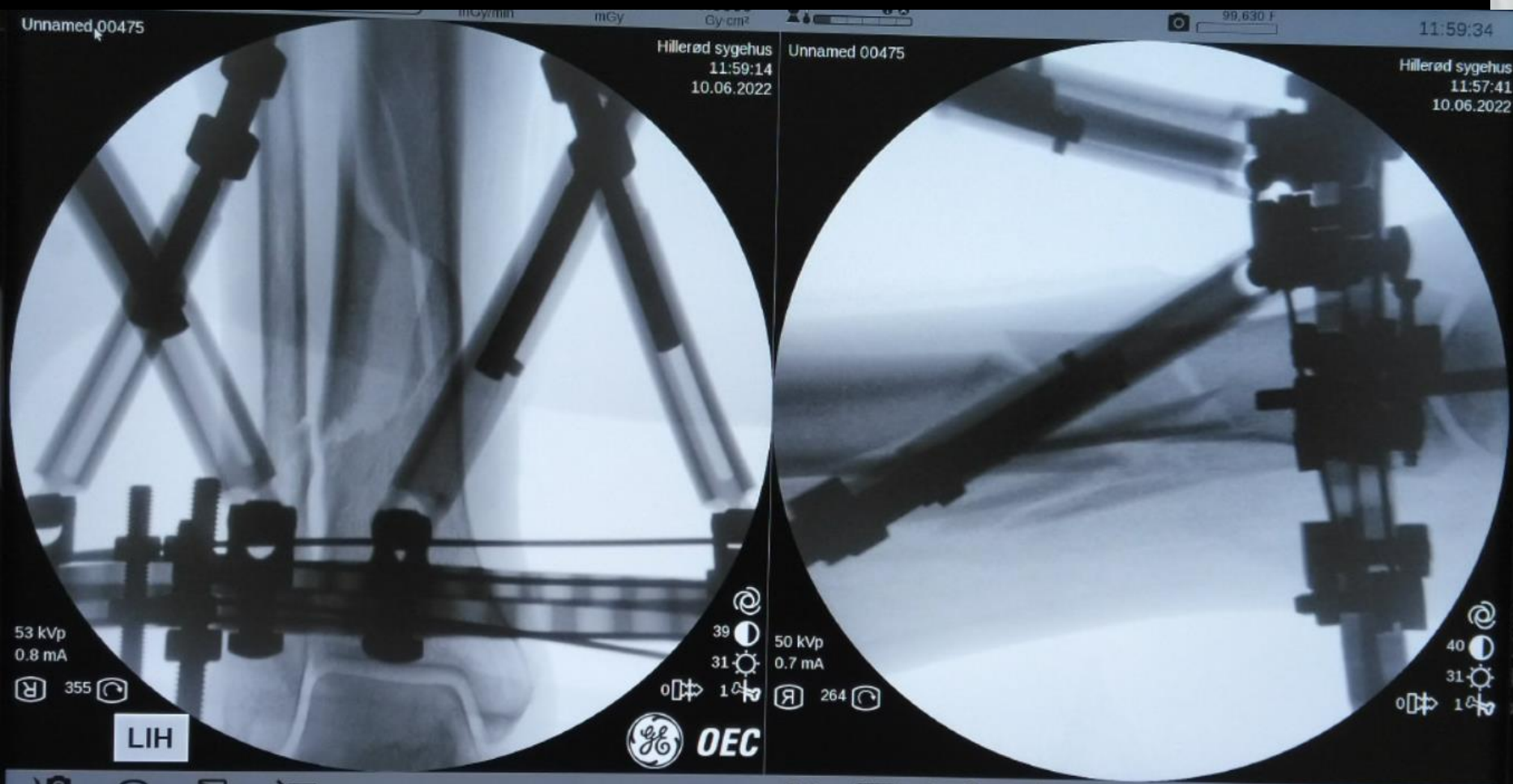

Dag 21



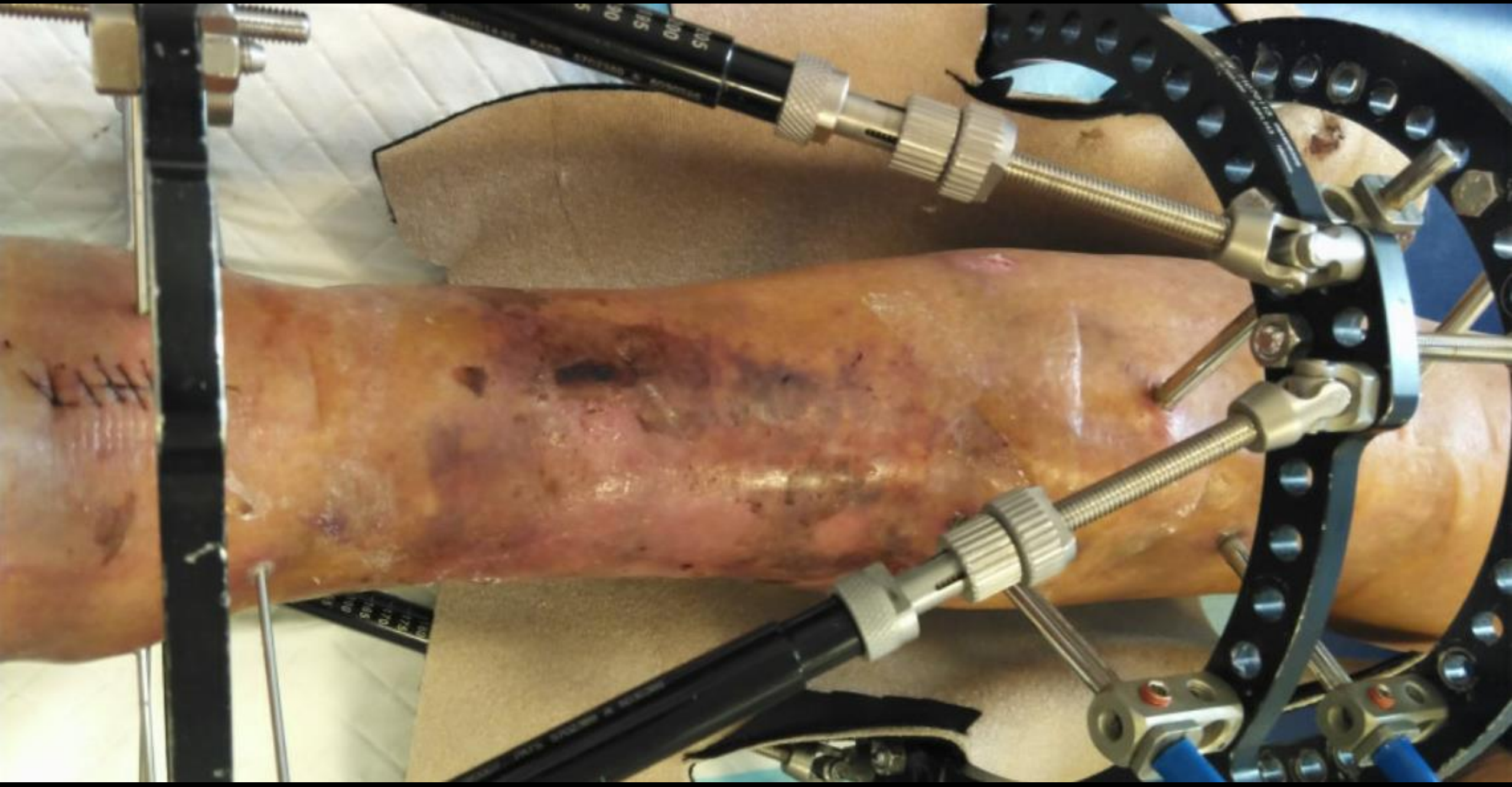

4½ month

Rammen fjernes



1½ year

Ingen smerter i distale crus
Frakturen helet



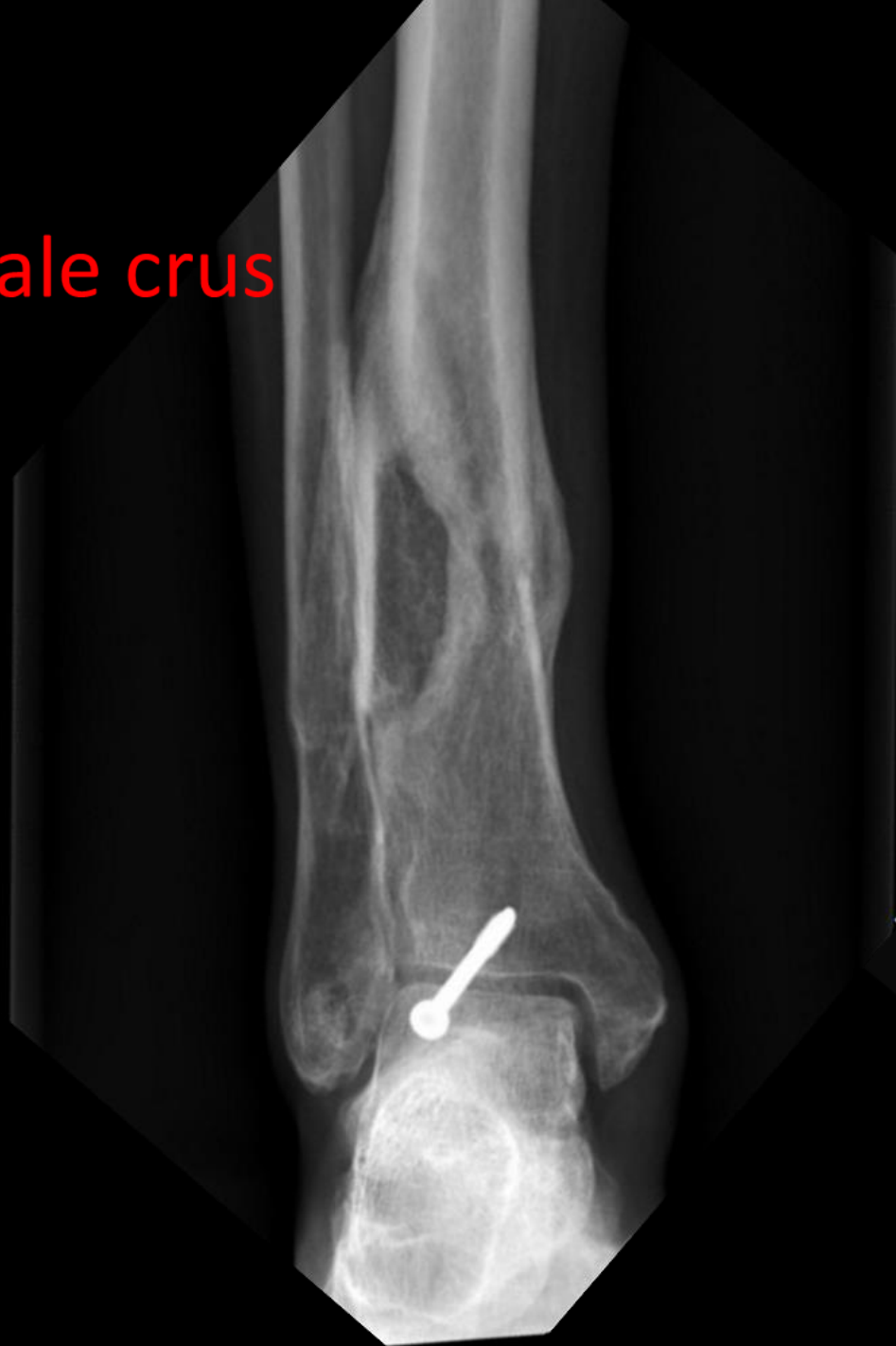

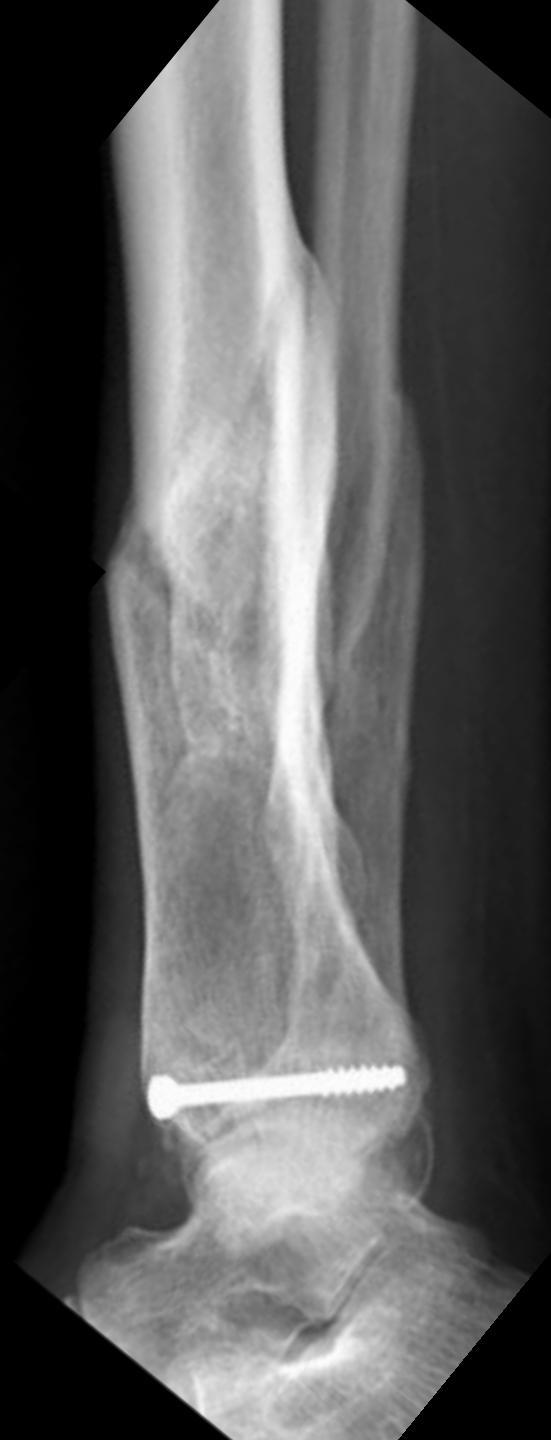

A fracture involves:



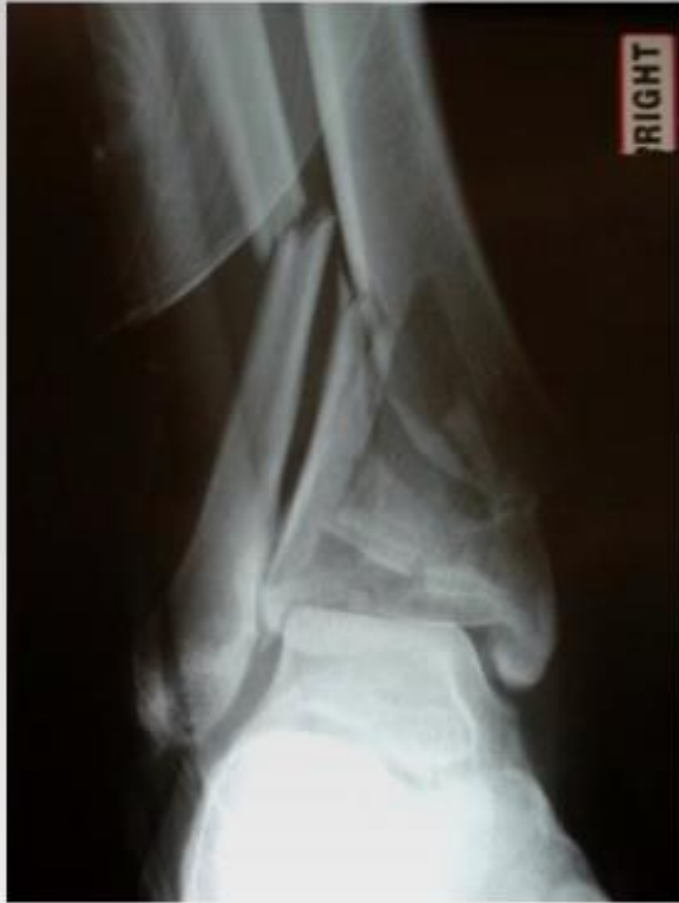

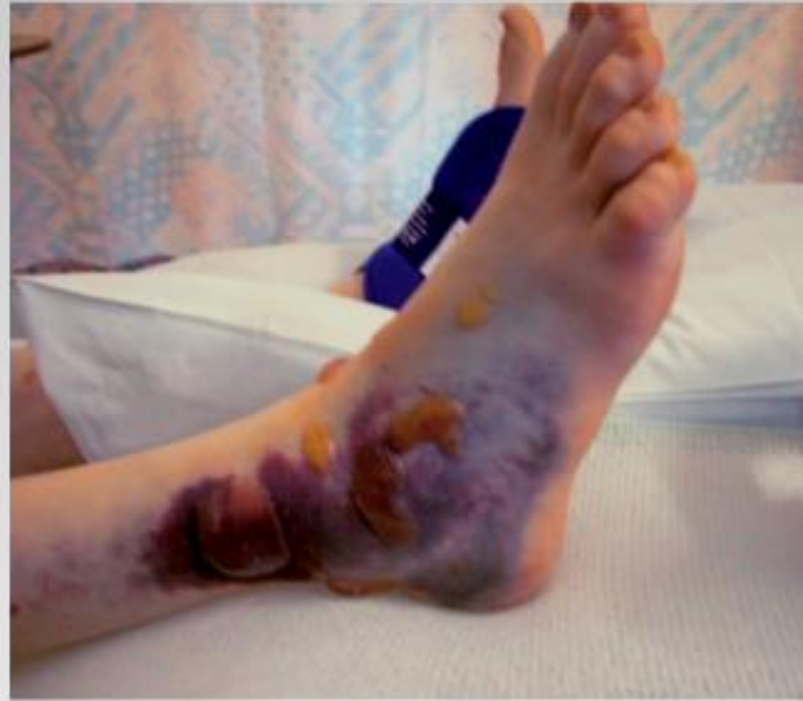

Skin
SC fat
Muscle
Periosteum
Bone

Zone of Injury

“A fracture is a soft tissue injury which happens to have a broken bone!”